

CORRELATION ANALYSIS OF PITUITARY LUTEINIZING AND SOMATOTROPIC CELLS IN MALE CADAVERS DURING AGING

Jovana Čukuranović-Kokoris¹, Jelena Marković-Filipović², Miodrag Djordjević^{3,4}, Braca Kundalić¹, Vesna Stojanović¹, Milena Trandafilović¹, Ivana Graovac¹, Verica Milošević¹, Rade Čukuranović¹

This manuscript focused on examining the correlation between immunoreactive luteinizing (LH) and immunoreactive somatotropic (GH) cells in men during ageing. Anti-LH and anti-GH are the antibodies used to label the mentioned pituitary cells in 14 male cadavers. The cells identified in this way were analyzed with ImageJ. The obtained results were statistically analyzed using the SPSS statistical software package. The results of the morphometric analysis showed that during ageing, the surface area of LH and GH cells increased significantly ($p < 0.05$), and that the nuclear-cytoplasmic ratio decreased, and that the obtained changes were particularly significant ($p < 0.05$) in elderly cadavers over 70 years of age. These results showed that after the mentioned period, there was a hypertrophy of the examined cells. The resulting changes were of a functional nature and showed that cadavers after the age of 70 have a significantly reduced hormonal capacity. Based on this, it can be concluded that the investigated morphometric parameters of gonadotropic LH and GH cells correlate significantly, which indicates the parallel occurrence of adaptation and compensatory mechanisms in these cells in men during ageing.

Acta Medica Medianae 2024; 63(1): 90-96.

Key words: aging, men, immunoreactive luteinizing cells, immunoreactive somatotropic cells, immunohistomorphometry

¹University of Niš, Faculty of Medicine, Department of Anatomy, Niš, Serbia

²University of Novi Sad, Faculty of Sciences, Department of Biology and Ecology, Novi Sad, Serbia

³University of Niš, Faculty of Medicine, Niš, Serbia

⁴University Clinical Center, Clinic for Endocrine Surgery, Niš, Serbia

Contact: Jovana Čukuranović-Kokoris
Dr Zorana Djindjić Blvd. 81, 18000 Niš, Serbia
E-mail: jovana.cukuranovic.kokoris@medfak.ni.ac.rs
Phone: 064 529 5576

characterized by progressive dysfunction of the hypothalamus-pituitary-testis system, reduction of maximum and average luteinizing hormone (LH) pulse amplitude, reduction of LH concentration and reduction of negative feedback mediated by testosterone (4). Literature data show that ageing is not associated with any measurable disturbance of gonadotropic secretion either active or immunologically reactive LH cells (5). The causes of such progressively dysregulated LH secretion and testosterone release are still unclear. Decreased expression of androgen receptors in the brain and pituitary gland in older men may be the reason for impaired testosterone feedback efficiency (6).

The activity of the somatotropic axis changes during life

Introduction

Ageing in humans leads to physical, mental and functional changes over time, which is reflected in the dysfunction of the neuroendocrine system (1). The ageing process has always attracted the attention of many researchers, especially in recent decades when people's life expectancy has increased (2). Therefore, the study of endocrine regulation of the ageing process occupies a significant place in many scientific studies of researchers around the world (3). Late hypogonadism or gonadopause is

Hull and Harvey (7) have suggested that growth hormone (GH) may affect gonadal function by increasing gonadotropin secretion in the hypothalamus and pituitary gonadotropic cells. GH secretion rises during gestation, falls during the neonatal period, remains stable during childhood, rises during puberty, and afterwards drops during adult life (8). It has been observed that the synthesis of GH decreases by 14% per decade and that over 35% of men have a deficiency of this hormone at the age of 60 (9). GH levels decline

significantly in people over 70 years of age and represent about one-third of the value compared to late puberty (10). The causes and mechanisms responsible for somatopause and late hyposomatotropism have not been sufficiently studied and described in the literature.

Based on these and other observations in the literature, it is clear that functional disorders during ageing at the level of two human anabolic axes, gonadotropic and somatotropic, are currently not adequately histomorphologically analyzed and described. Precisely because of the many unknown facts about the relationship between LH and GH cells during ageing, the focus of this work was to examine the correlation of immunohistological characteristics of gonadotropic LH and GH cells in men during ageing.

Materials and Methods

Pituitaries for this research were taken from 14 male cadavers aged 41 to 87 years. The cadaveric material was taken in accordance with the ethical norms approved by the Ethics Committee of the Faculty of Medicine of the University of Niš (Decision No. 12-2307-2/8 of March 10, 2016), which regulates the use of cadaveric material in biomedical research. Autopsy material was taken during a routine autopsy at the Center for Forensic Medicine in Niš, Serbia, within a period of no longer than 24 hours. The cadavers used in this study had not been diagnosed with neurological, endocrine or psychiatric disorders during life. No visible damage to the brain or pituitary gland was observed during the autopsy. The obtained cadaveric material was divided into groups that were described in detail in our earlier work (11). Isolated pituitary glands of male

cadavers were immunohistomorphometrically processed according to a previously established procedure (12–15).

Statistical analysis

All obtained results were statistically processed using the SPSS software package (version 16) and analyzed using One Way ANOVA and Tukey-Kramer post hoc test.

Results

In the pars distalis of the pituitary gland of men aged 47 and 87 years, LH cells were oval or polygonal in shape and centrally scattered in the lateral wings of the adenohypophysis, while in the mucoid, wedge-shaped part of the gland, these cells were localized within acinar formations (Fig. 1A, B). The cytoplasm contained numerous secretory granules and was darkly stained, with a markedly granular appearance (Figures 1A and 1B). In 87-year-old men, more numerous, oval LH cells had eccentrically smaller, hyperchromatic, immunonegative nuclei compared with younger cases (Figure 1B). Immunoreactive GH cells were polygonal in shape and with an eccentric euchromatic nucleus (Figures 2A and 2B). In younger cases, GH cells were rare and scattered in the pars intermedia, while their presence in the lateral wings of the adenohypophysis was much more noticeable (Figure 2A). In older cases, these cells were larger, showing a slightly stronger immunoreactive reaction in the pars intermedia of the adenohypophysis (Figure 2B).



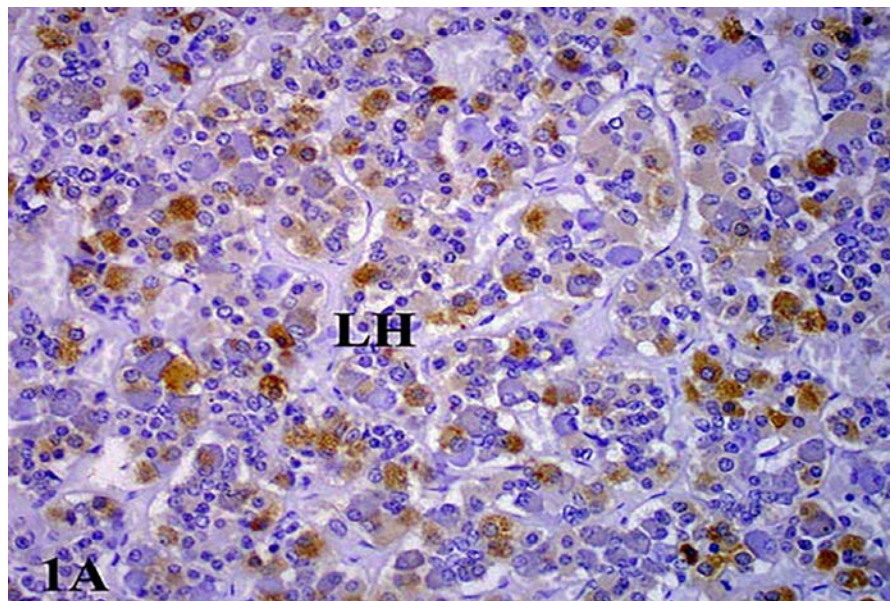

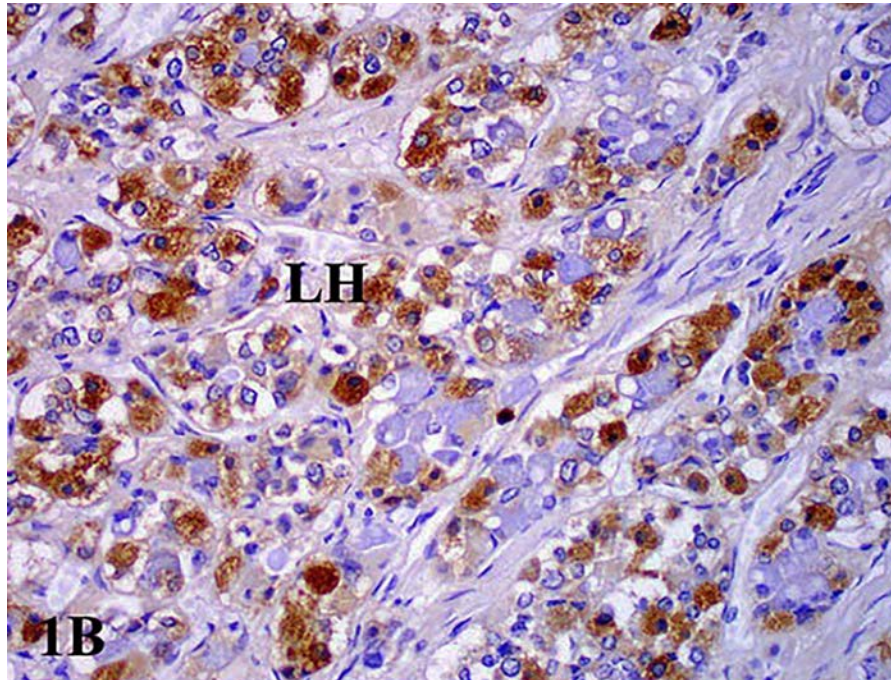

Figure 1. Representative micrographs of immunopositive LH cells in a 41 years old man, with eccentric or central euchromatic nuclei (marked with arrows) (A); large immunopositive LH cells with small eccentric hyperchromatic nuclei in a 87 years old man (B), PAP, objective lens magnification 10x



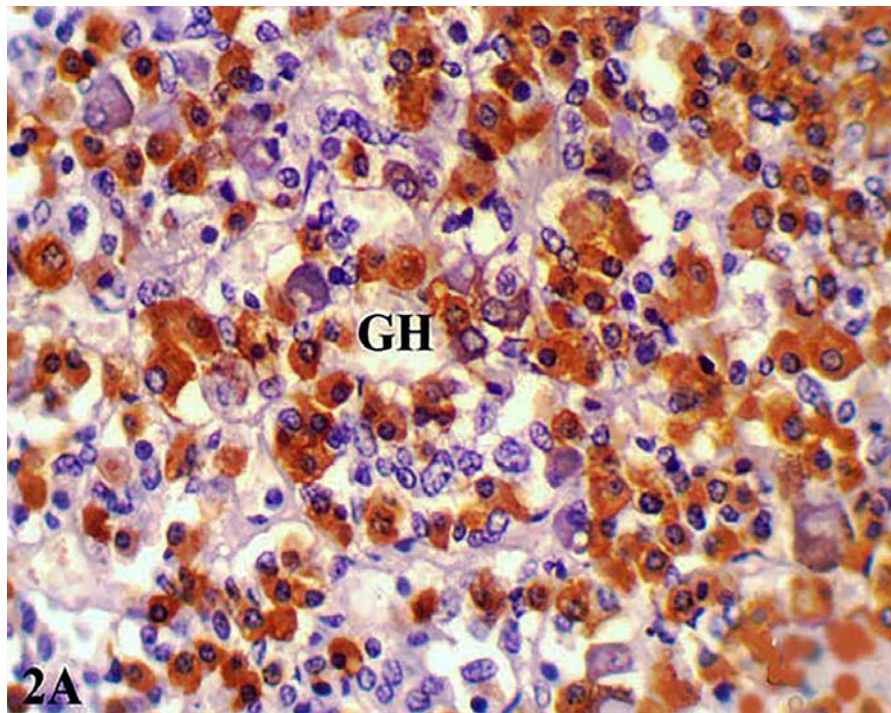

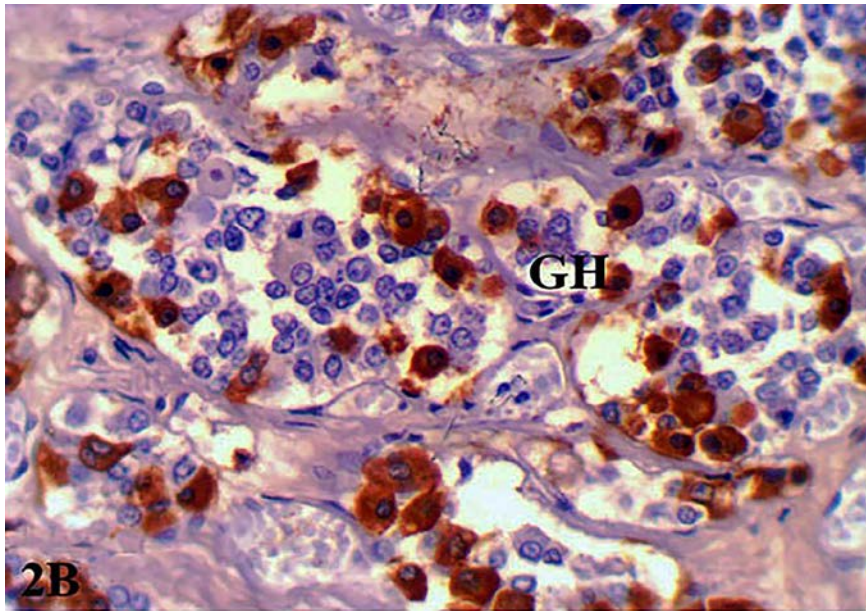

Figure 2. Representative micrographs of immunopositive GH cells in a younger man: these are predominantly polygonal, with eccentric euchromatic nuclei (A); large GH cells with immunopositive cytoplasm, with eccentric hyperchromatic immunonegative nuclei in an older man (B), PAP 40x

Table 1 shows the correlation of the same parameters of GH cells. Other morphometric parameters of LH and GH pituitary immunoreactive cells in the analyzed cases. The area and nuclear-cytoplasmic ratio of LH cells statistically significantly ($p < 0.05$) correlated with two groups of cells.

Table 1. Correlation between morphometric parameters of gonadotropic LH and somatotropic cells of the adenohypophysis in the analyzed cases

Parameter		A_{GH}	A_{NGH}	$(N/C)_{GH}$	V_{VGH}
A_{LH}	R	0.69	-0.1	-0.65	-0.02
	ρ	0.006	0.74	0.012	0.94
	N	14	14	14	14
A_{NLH}	R	0.36	0.34	-0.01	-0.24
	ρ	0.2	0.24	0.96	0.41
	N	14	14	14	14
$(N/C)_{LH}$	R	-0.47	0.31	0.65	-0.14
	ρ	0.09	0.29	0.012	0.64
	N	14	14	14	14
V_{VLH}	R	0.38	0.06	-0.31	0.21
	ρ	0.18	0.83	0.28	0.47
	N	14	14	14	14

A_{GH} – area of GH cells; A_{NGH} – area of GH nuclei; $(N/C)_{GH}$ – nuclear–cytoplasmic ratio of GH cells; V_{VGH} – volume density of GH cells; A_{LH} – area of LH cells; A_{NLH} – area of LH nuclei; $(N/C)_{LH}$ – nuclear–cytoplasmic ratio of LH cells; V_{VLH} – volume density of LH cells

Discussion

During ageing, somatopause occurs, which is characterized by a decrease in the level of GH in the blood (16). The correlation between reproductive status and GH secretion, indicates that GH may have a modulating role during this process (7). Osamura and Watanabe (17) showed that in the normal adult anterior pituitary, about 10% of GH cells contained beta LH and alpha and beta follicle-stimulating hormone (FSH) subunits, and had an appearance that suggested the coexistence of GH with gonadotropic LH and FSH.

Changes in the adenohypophysis are a link in the chain of changes that include the hypothalamic-pituitary axis, hypothalamic-somatotropic axis and hypothalamic-pituitary-adrenal axis (16, 18–19).

The analysis of immunohistochemically labeled LH and GH cells of the pituitary gland of an 87-year-old man showed that they were larger, more often oval and with an eccentric, smaller, hyperchromatic nucleus compared to younger cases. The obtained results of the analysis of gonadotropic LH cells were in accordance with our previous work (14). In younger cases, GH cells showed a slightly stronger immunopositive response in the pars intermedia of the adenohypophysis. Results similar to ours were obtained by Antić et al. (20), who examined immunoreactive GH cells in 27 cadavers of both sexes, aged from 30 to 90 years. In contrast to our results, Sun et al. (21) showed that human pituitary GH-immunopositive cells decrease during

ageing. Published results of the study by Sano et al. (22), showed that in 88% of elderly people, mostly men, interstitial perivascular fibrosis was present, which progressed over time and affected the parenchyma of the anterior pituitary gland.

The obtained results showed that the surface area and nuclear-cytoplasmic ratio of immunoreactive LH cells are significantly correlated with the surface area of immunoreactive GH cells. Previous studies have shown that in elderly men, the correlation between morphometric parameters of gonadotropic LH and somatotropic cells is the result of anabolic synergy of GH and androgens under normal physiological conditions (23).

Conclusion

A significant correlation between some of the examined morphometric parameters of gonadotropic LH and GH cells indicates the parallel occurrence of adaptation, i.e. compensatory mechanisms, in these cells in men during ageing, or their potential mutual interaction during this process.

Acknowledgments

This work was supported by the Ministry of Education, Science and Technological Development of the Republic of Serbia (Grant Number: 451-03-9/2021-14/200113).

References

1. Dwyer J, Aftab A, Radhakrishnan R, Widge A, Rodriguez C, Carpenter L, et al. Hormonal treatments for major depressive disorder: state of the art. *Am J Psychiatry* 2020;177(8):686-705. [[CrossRef](#)] [[PubMed](#)]
2. Ferrucci L, Gonzalez-Freire M, Fabbri E, Simonsick E, Tanaka T, Moore Z, et al. Measuring biological aging in humans: A quest. *Aging Cell* 2020;19(2):e13080. [[CrossRef](#)] [[PubMed](#)]
3. Jones CM, Boelaert K. The endocrinology of aging: a mini review. *Gerontology* 2015;61(4):291–300. [[CrossRef](#)] [[PubMed](#)]
4. Roelfsema F, Liu PY, Takahashi PY, Yang RJ, Veldhuis JD. Dynamic interactions between LH and testosterone in healthy community-dwelling men: impact of age and body composition. *J Clin Endocrinol Metab* 2020;105(3):e628-41. [[CrossRef](#)] [[PubMed](#)]
5. Mulligan T, Iranmanesh A, Kerzner R, Demers LW, Veldhuis JD. Two-week pulsatile gonadotropin releasing hormone infusion unmasks dual (hypothalamic and Leydig cell) defects in the healthy aging male gonadotropic axis. *Eur J Endocrinol* 1999;141(3):257–66. [[CrossRef](#)] [[PubMed](#)]
6. Veldhuis JD. Aging and hormones of the hypothalamo-pituitary axis: gonadotropic axis in men and somatotrophic axes in men and women. *Ageing Res Rev* 2008;7(3):189–208. [[CrossRef](#)] [[PubMed](#)]
7. Hull KL, Harvey S. GH as a co-gonadotropin: the relevance of correlative changes in GH secretion and reproductive state. *J Endocrinol* 2002;172(1):1-19. [[CrossRef](#)] [[PubMed](#)]
8. Melmed S, Kleinberg D, Ho K. Pituitary Physiology and Diagnostic Evaluation. In: Melmed S, Polonsky KS, Larsen PR, Konenbergh HM, editors. *Williams Textbook of Endocrinology*. 13th ed. Philadelphia: Elsevier Saunders; 2016;p.175-228. [[CrossRef](#)]
9. Sattler FR. Growth hormone in the aging male. *Best Pract Res Clin Endocrinol Metab* 2013;27(4):541-55. [[CrossRef](#)] [[PubMed](#)]
10. Adamo M, Farrar RP. Resistance training, and IGF involvement in the maintenance of muscle mass during the aging process. *Aging Res Rev* 2006;5(3):310-31. [[CrossRef](#)] [[PubMed](#)]
11. Čukuranović-Kokoris J, Đorđević M, Jovanović I, Kundalić B, Pavlović M, Graovac I, et al. Morphometric analysis of somatotrophic and folliculostellate cells of human anterior pituitary during ageing. *Srp Arh Celok Lek* 2022b;50(5-6):274-81. [[CrossRef](#)] [[PubMed](#)]
12. Milošević V, Brkić B, Velkovski SD, Sekulić M, Lovren M, Starčević V et al. Morphometric and functional changes of rat pituitary somatotropes and lactotropes after central administration of somatostatin. *Pharmacology* 1998;57(1):28-34. [[CrossRef](#)] [[PubMed](#)]
13. Starčević V, Milosevic V, Brkic B, Severs W. Somatostatin affects morphology and secretion of pituitary luteinizing hormone (LH) cells in male rats. *Life Sci* 2002;70(25):3019-27. [[CrossRef](#)] [[PubMed](#)]
14. Čukuranović Kokoris J, Jovanović I, Pantović V, Krstić, M, Stanojković M, Milošević V, et al. Morphometric analysis of the folliculostellate cells and luteinizing hormone gonadotropic cells of the anterior pituitary of the men during the aging process. *Tissue Cell* 2017;49(1):78-85. [[CrossRef](#)] [[PubMed](#)]
15. Čukuranović -Kokoris J, Ajdžanović V, Pendovski L Ristić N, Mlošević V, Dovenska M, et al. The effects of long-term exposure to moderate heat on rat pituitary ACTH cells: Histological and hormonal study. *Acta Vet (Beograd)* 2022;72(1):1-15. [[CrossRef](#)] [[PubMed](#)]
16. Ajdžanović V, Trifunović S, Miljić D, Šošić-Jurjević B, Filipović B, Miler M, et al. Somatopause, weaknesses of the therapeutic approaches and the cautious optimism based on experimental aging studies with soy isoflavones. *EXCLI Journal* 2018;17:279-301. [[CrossRef](#)] [[PubMed](#)]
17. Osamura RY, Watanabe K. Immunohistochemical colocalization of growth hormone (GH) and alpha subunit in human GH secreting pituitary adenomas. *Virchows Arch A Pathol Anat Histopathol* 1987;411(4):323-30. [[CrossRef](#)] [[PubMed](#)]
18. Milošević V, Severs W, Ristić N, Manojlović-Stojanoski M, Popovska-Perčinić F, Šošić-Jurjević B, et al. Soy isoflavone effects on the adrenal glands of orchidectomized adult male rats: a comprehensive histological and hormonal study. *Histol Histopathol* 2018;33(8):843-57. [[CrossRef](#)] [[PubMed](#)]
19. Miler M, Živanović J, Ajdžanović V, Milenković D, Jarić I, Šošić-Jurjević B, et al. Citrus flavanones upregulate thyrotroph sirt1 and differently affect thyroid Nrf2 expressions in old-aged wistar rats. *J. Agric. Food Chem* 2020;68(31):8242–54. [[CrossRef](#)] [[PubMed](#)]
20. Antić VM, Stefanović N, Jovanović I, Antić M, Milić M, Krstić M, et al. Morphometric analysis of somatotrophic cells of the adenohypophysis and muscle fibers of the psoas muscle in the process of aging in humans. *Ann Anat* 2015;200:44–53. [[CrossRef](#)] [[PubMed](#)]
21. Sun YK, Xi YP, Fenoglio CM, Pushparaj N, O'Toole KM, Kledizik GS, et al. The effect of age on the number of pituitary cells immunoreactive to growth hormone and prolactin. *Hum Pathol* 1984;15(2):169-80. [[CrossRef](#)]
22. Sano T, Kovacs KT, Scheithauer BW, Young WF Jr. Aging and the human pituitary gland. *Mayo Clin Proc* 1993; 68(10): 971-7. [[CrossRef](#)] [[PubMed](#)]
23. van der Spoel E, Roelfsema F, van Heemst D. Relationships between 24-hours LH and testosterone concentrations and with other pituitary hormones in healthy older men. *J Endocr Soc* 2021;5(9):1-15. [[CrossRef](#)] [[PubMed](#)]

Originalni rad

UDC: 616-053.9-055.1:591.481.2
doi: 10.5633/amm.2024.0110

KORELACIONA ANALIZA LUTEINIZIRAJUĆIH I SOMATOTROPNIH ĆELIJA HIPOFIZE KOD MUŠKIH KADAVERA TOKOM STARENJA

Jovana Čukuranović Kokoris¹, Jelena Marković Filipović², Miodrag
Đorđević^{3,4}, Braca Kundalić¹, Vesna Stojanović¹, Milena Trandafilović¹,
Ivana Graovac¹, Verica Milošević¹, Rade Čukuranović¹

¹Univerzitet u Nišu, Medicinski fakultet, Katedra za anatomiju, Niš, Srbija

²Univerzitet u Novom Sadu, Prirodno-matematički fakultet, Departman za biologiju i ekologiju, Novi
Sad, Srbija

³Univerzitet u Nišu, Medicinski fakultet, Niš, Srbija

⁴Univerzitetski klinički centar Niš, Klinika za endokrinu hirurgiju, Niš, Srbija

Kontakt: Jovana Čukuranović Kokoris
Bulevar dr Zorana Đinđića 81, 18000 Niš, Srbija
E-mail: jovana.cukuranovic.kokoris@medfak.ni.ac.rs
Telefon: 064/529-55-76

U fokusu ovog rada bilo je ispitivanje korelacije imunoreaktivnih luteinizirajućih (LH) i imunoreaktivnih somatotropnih (GH) ćelija kod muških kadavera tokom starenja. Anti-LH i anti-GH antitela obeležila su gorepomenute ćelije hipofize kod 14 muških kadavera. Ćelije identifikovane na ovaj način analizirane su sistemom *ImageJ*. Dobijeni rezultati statistički su analizirani pomoću statističkog softverskog paketa SPSS. Rezultati morfometrijske analize pokazali su da se tokom starenja površina LH i GH ćelija značajno povećala ($p < 0,05$), da se nuklearno-citoplazmatski odnos smanjio, kao i da su dobijene promene bile od posebnog značaja ($p < 0,05$) kod kadavera muškaraca starijih od 70 godina. Ovakvi rezultati ukazali su na to da je nakon 70. godine starosti došlo do hipertrofije ispitivanih ćelija. Nastale promene bile su funkcionalne prirode i pokazale su da je hormonski kapacitet bio značajno smanjen kod kadavera muškaraca koji su imali više od 70 godina. Na osnovu navedenog, može se zaključiti da ispitivani morfometrijski parametri gonadotropnih LH i GH ćelija značajno koreliraju, što može upućivati na paralelnu pojavu adaptacionih i kompenzacionih mehanizama u pomenutim ćelijama kod muškaraca u procesu starenja.

Acta Medica Medianae 2024; 63(1): 90-96.

Ključne reči: starenje, muškarci, imunoreaktivne luteinizirajuće ćelije, imunoreaktivne somatotropne ćelije, imunohistomorfometrija

"This work is licensed under a Creative Commons Attribution 4.0 International (CC BY 4.0) Licence".